International Journal of Hematology-Oncology and Stem Cell Research

Multiple Cranial Nerve Palsy Concomitant with Leptomeningeal Involvement in Multiple Myeloma: A Case Report and Review of Literature

Neda Pak¹, Fatemeh Shakki Katouli¹, Amir Reza Radmard¹, Mohammad Hassan Shaki Katuli², Mohamad Mehdi Rezwanifar², Negar Sepehri Boroujeni³

¹Department of Radiology, Shariati Hospital, Tehran University of Medical Sciences, Tehran, Iran ²Department of Cardiology, Tehran Heart Center, Tehran University of Medical Sciences, Tehran, Iran ³Department of Pathology, Shariati Hospital, Tehran University of Medical Sciences, Tehran, Iran

Corresponding Author: Fatemeh Shakki Katouli, Department of Radiology, Shariati Hospital, Tehran University of Medical Sciences Tehran, Iran Tel.: +98 911 373 4594 Fax: +98 21 88633039 22 E-mail: Fatemeh.shakki@gmail.com

> Received: 7, Jan, 2017 Accepted: 16, Jun, 2017

ABSTRACT

Neurologic symptoms are quite common in multiple myeloma, but direct invasion of central nervous system is extremely rare. Leptomeningeal multiple myeloma, as a rare neurological manifestation of multiple myeloma, presents with impairment of consciousness, cranial nerve palsies and convulsions. Here, we describe a 52-year- old male patient, known case of multiple myeloma, who presented with bilateral visual loss and difficulty in swallowing.

Keywords: Multiple myeloma, Diagnosis, Neuroimaging

INTRODUCTION

Multiple myeloma (MM) is a malignant disorder characterized by the proliferation of a single clone of plasma cells in the bone marrow (BM)¹. The disease typically restricted to the BM and the skeletal system ².

Neurological complications of MM are not unusual; however, direct involvement of the central nervous system (CNS) is extremely rare³. CNS involvement as defined by the detection of malignant plasma cells in the cerebrospinal fluid (CSF) occurs in about 1% of patients and includes localized intra-parenchymal lesion, solitary cerebral plasmacytoma or leptomeningeal multiple myeloma (LMM)⁴. LMM presents with impairment of consciousness, cranial nerve palsies and convulsions. Presence of atypical plasma cells in the CSF is an important finding for the diagnosis of meningeal myeloma⁵. CSF analysis which is abnormal in all patients reveals pleocytosis and elevated protein content in association with positive cytological findings. Specific magnetic resonance imaging (MRI) findings which are suggestive of CNS involvement includes leptomeningeal contrast enhancement and meningeal-based lesions sometimes masquerading as intra-parenchymal lesions⁶.

The reported median interval from initial diagnosis of MM to the CNS involvement is about 11 to 13

months⁷. The prognosis of these patients is very poor, and median survival from the time of diagnosis is 2.0 months^{8, 9}.

Case presentation

Clinical history

The patient is a 52-years-old male, known case of multiple myeloma from 22 months ago, who presented with bilateral visual loss (more severe in left side) and difficulty in swallowing. He had previously received systemic chemotherapy based on the diagnosis of refractory multiple myeloma.

His first presentation was generalized bone pain. After the confirmation of MM diagnosis, he received VAD regimen (Vincristine, Adriamycin, and Dexamethasone) which resulted in remission (normal serum protein electrophoresis and less than 5% plasma cell in bone marrow aspiration). After remission, at the time he was candidate for bone marrow transplantation, the myeloma relapsed with presentation of multiple cutaneous nodules. This time the patient underwent VTD regimen chemotherapy (Velcade, Thalidomide and Dexamethasone) again. About one month later, he admitted to emergency department with neurologic complaints. Abnormal neurologic examination at the time of admission included left eye blindness with optic disc atrophy, pupil mydriasis and non-reactivity, right eye blurred vision with pupil mydriasis and reactivity, a decrease in gag reflex, a decrease of muscle forces in upper and lower limbs (4+ and 4-, respectively), the absence of deep tendon reflex, waddling gait and impaired tandem gait. Mental status was normal.

Imaging

Brain and orbital MRI with administration of showed diffuse nodular contrast media enhancement and thickening along the most of cranial nerves, including optic nerves and optic chiasm (Figure 1), 5th, 7th, 8th, 9th nerves (Figure 2), Meckel's caves and cavernous sinuses. Moreover, a 9*10mm enhancing extra-axial meningeal-based nodule adjacent to right paracentral gyrus and some enhancing osseous lesions in clivus and right occipital condyle were detected due to MM.

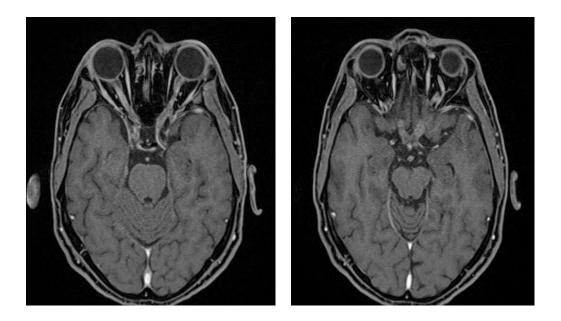

Figure 1: In T1- weighted post-contrast images, there is thick and nodular contrast enhancement along the optic nerves (left) and the optic chiasm (right)

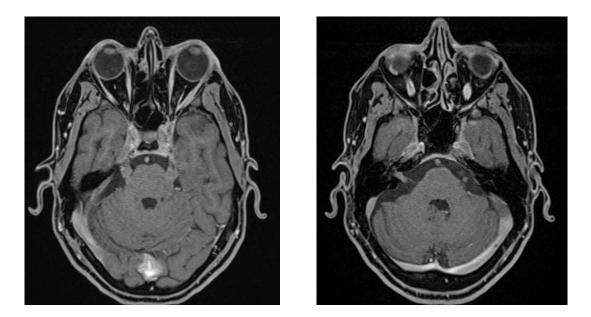

Figure 2 : In T1 -weighted post- contrast images, there is diffuse bilateral nodular contrast enhancement along the 5th (left), 7th and 8th cranial nerves (right)

Laboratory findings

On the first admission, the supportive lab finding for multiple myeloma was M-spike in late gamma region in protein electrophoresis. After first relapse, an abnormal band in the late-gamma region was detected.

Laboratory data at the first day of admission were as follows:

Blood chemistry as: BUN=19, Cr=0.7, Na=142, k=4.8, Ca=8.9, AST=20, ALT=15, ALP=81

- Peripheral blood as: WBC count=6700 , Hemoglobin= 14.2 , platelets= 229000

- CSF analysis as: protein=397 , glucose=58 , RBC=52 ,WBC=425 (many plasma cells) , LDH=57

- Negative CSF smear and culture

The CSF specimen was semi-clear in the gross examination, so the sample was centrifuged, and then slides were prepared and stained by Wright method. In microscopic exam sheets of plasma cells were identified (Figures 1, 2).

Considering the underlying disease, plasma cell infiltration of cranial nerves was considered as the top differential diagnosis and confirmed by CSF analysis. The presence of monoclonal plasma cells in CSF analysis proved CNS involvement.

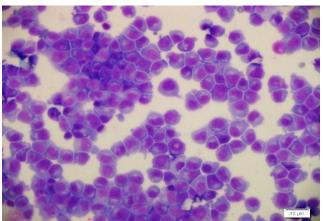

Figure 4: In microscopic exam, sheets of plasma cells were identified.

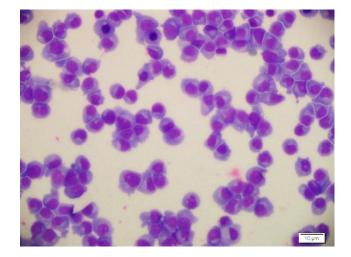

Figure 5: Aggregates of plasmacytoid cells. Some mitotic figures are present (arrow).

Therapeutic approach

After diagnosis of LMM, treatment changed to intrathecal chemotherapy. After one course, because of severe spasticity, intrathecal chemotherapy was stopped, and the therapeutic plan changed to radiotherapy.

Literature review

Multiple myeloma represents a heterogeneous collection of several different cytogenetically distinct plasma cell malignancies. Neurologic symptoms are quite common in MM including spinal cord compression by a soft-tissue plasmacytoma or bone fragments of a fractured metabolic vertebral bodv. encephalopathy secondary to hypercalcemia or uremia, peripheral neuropathies in the context of amyloidosis or treatment toxicities and hyper viscosity symptoms. Usually, positive CSF analysis associated with plasma cells is considered as a confirmatory evidence of leptomeningeal involvement. In our review, all cases had a positive CSF analysis for malignant cells. Several mechanisms have been proposed for LMM including direct invasion from contiguous involved bone (by a lytic lesion erodes the skull and dura matter) or hematogenous spread as seen in plasma cell leukemia ¹⁰⁻¹⁴. This review of literature yielded 9 articles including 11 different patients reported of MM with leptomeningeal involvement and cranial nerve palsies. Six cases were male and 5 were female. The average age at the time of diagnosis was 59 years. There were 2 cases of IgA myeloma subtype who showed the highest CSF plasma cell count (548 * 10⁶ / liter), either the highest CSF protein level (185 g/dl) in comparison with other subtypes. All patients had received intrathecal chemotherapy. Unfortunately, most of the patients had a poor prognosis after confirmation of leptomeningeal involvement by CSF analysis. The mean overall survival after CNS involvement was 3.5 months, (rang 1 - 9 months). Similar results were reported by Nieuwenhuizen et

al9. They summarized the clinical and laboratory characteristics and treatment modalities of 109 patients with LMM, and demonstrated that the overall median survival from the time of diagnosis to death was 2.0 months (range 0.1-25 months). Patients who were treated with cranial irradiation (CI) had a significantly (P = 0.004) longer survival compared with patients without CI. In this review, 9 patients had only one cranial nerve palsy (most commonly second cranial nerve), while 2 patients had multiple cranial nerve palsies and concurrent involvement of 3rd, 5th and 7th nerves were reported in both of them. Although direct involvement of cranial nerves has been reported in the course of refractory MM and it is very rare at initial presentation, such combinations of cranial nerve involvement (2nd, 5th, 7th, 8th, 9th, and 10th) and MRI features have made this case interesting. MRI is a useful tool in assessment of such patients, although may be negative in about 10% of patients and the diagnosis should be confirmed by CSF analysis in all patients. The usual differential diagnosis of LMM in imaging studies includes metastasis, lymphoma, plasmacytoma, meningioma, dural granulocytic sarcoma, infectious meningitis, and leptomeningeal carcinomatosis¹⁵. Unfortunately, no guideline has been established for treatment of LMM. Many novel strategies are being employed to increase efficacy of treatment in MM. Some recent combination therapies are IMiD and PI-based combination regimens, HDACI-based regimens combination and antibody-based combination regimens ¹⁶. But, there is also concern about adverse effects of these new programs like extra medullary plasmacytoma and CNS myelomatosis^{9,17,18}. Many other engineered immune response based agents against MM are in preclinical models that may soon make their way to the clinic¹⁹. Finally, we suggest a prospective, multicenter, randomized trial for evaluation of several treatment modalities for this rare but tragic disease entity.

Table 1: Results of review the literature													
Report	Case	Age/Sex	Myeloma type	Cranial nerve palsies	Interval from Diagnosis to Developm ent of Meningeal disease (month)	Plasma cells (* 106 / iter)	Protein (g /dl)	Cranial irradiation	Intrathecal chemotherapy	Corticosteroids	Response	Autopsy	Survival from diagnosis of mening eal disease (month)
Woodruff, R K20 (1982)	1	69 / M	IgG	3,5,7,9,10	17	47	NA	+	+	+	-	+	NA
	1	65 / F	Kapp a Light chain	NA	7	186	0.93	-	+	+	-	-	3
Leifer, D21 (1992)	2	69 / F	lgG Lamb da	3,5,7,8	24	90	5.2	-	+	-	-	NA	1.5
	3	54 / M	lgG Lamb da	NA	5	566	9.25	+	+	+	-	+	5
Pizzuti, P22 (1997)	1	54 / M	Карр а	NA	0	9	1.45	-	+	-	-	NA	1.5
Roddie, P23 (2000	1	55 / F	Карр а	5	15	0	1.13	-	+	-	+	-	-
Yeung, SoniaN24 (2008)	1	69 / M	lgG	2	6 yrs	NA	NA	+	+	+	-	+	1
Riley, Jenny M25 (2011)	1	58 / F	IgAk	2	14	NA	NA	+	+	+	-	NA	NA
Grisold, A26 (2014)	1	66 / M	Lamb da Light chain	6	20	275	83	-	+	-	-	-	9

CONCLUSION

MRI is a useful tool in assessment of LMM, although may be negative in about 10% of patients and the diagnosis should be confirmed by CSF analysis. Presence of atypical plasma cells in the CSF is an important finding for the diagnosis of LMM. To confirm the diagnosis and evaluate the extent of disease, using MRI and lab tests are recommended.

CONFLICT OF INTEREST

The authors declare no conflict of interests.

REFERENCES

1. Kyle RA, Rajkumar SV. Criteria for diagnosis, staging, risk stratification and response assessment of multiple myeloma. Leukemia. 2009; 23(1):3-9.

2. Bladé J, de Larrea CF, Rosiñol L. Extramedullary involvement in multiple myeloma. Haematologica. 2012; 97(11):1618-9.

3. Yellu MR, Engel JM, Ghose A, et al. Overview of recent trends in diagnosis and management of leptomeningeal multiple myeloma. Hematol oncol. 2016.34(1):2-8.

4. Fassas AB, Muwalla F, Berryman T, et al. Myeloma of the central nervous system: association with high-risk chromosomal abnormalities, plasmablastic morphology and extramedullary manifestations. Br of Haematol. 2002; 117(1):103-8.

5. Halczuk I, Iłzecka J, Stelmasiak Z. [Myelomatous meningitis: a case report]. Neurol Neurochir Pol. 1998. 33(6):1425-33.

6. Schluterman KO, Fassas AB, Van Hemert RL, et al. Multiple myeloma invasion of the central nervous system. Arch Neurol. 2004; 61(9):1423-9.

7. Kalita LK, Kalita C, Gogoi PK, et al. Multiple Myeloma Presenting As Third Cranial Nerve Palsy: A Rare Case Report. JEBMH. 2015; 2(15): 2375-2378.

8. Petersen SL, Wagner A, Gimsing P. Cerebral and meningeal multiple myeloma after autologous stem cell transplantation. A case report and review of the literature. Am J Hematol. 1999; 62(4):228-33.

9. Nieuwenhuizen L, Biesma DH. Central nervous system myelomatosis: review of the literature. Eur J Haematol. 2008; 80(1):1-9.

10. Lopes da Silva, R, Costa I, Prata M, et al. "Plasma cell meningitis: a rare neurological complication of multiple myeloma requiring a high index of suspicion." Acta Neurol Taiwan. 2011. 20(3): 209-12.

11. Bunn PJ, Schein PS, Banks PM, et al. Central nervous system complications in patients with diffuse histiocytic and undifferentiated lymphoma: leukemia revisited. Blood. 1976; 47(1):3-10.

12. Grossman SA, Krabak MJ. Leptomeningeal carcinomatosis. Cancer Treat Rev. 1999; 25(2):103-19.

13. Rosen ST, Aisner J, Makuch RW, et al. Carcinomatous leptomeningitis in small cell lung cancer: a clinicopathologic review of the National Cancer Institute experience. Medicine (Baltimore). 1982; 61 (1):45-53.

14. Boogerd W, Hart AA, van der Sande JJ, et al. Meningeal carcinomatosis in breast cancer. Prognostic factors and influence of treatment. Cancer. 1991; 67(6):1685-95.

15. Marini A, Carulli G, Lari T, et al. Myelomatous meningitis evaluated by multiparameter flow cytometry: report of a case and review of the literature. J Clin Exp Hematop. 2014; 54(2):129-36.

16. Méndez CE, Hwang BJ, Destian Set al. Intracranial multifocal dural involvement in multiple myeloma: case report and review of the literature. Clin Lymphoma Myeloma Leuk. 2010; 10(3):220-3.

17. Supko JG, Eder JP, Lynch TJ, et al. Pharmacokinetics of irinotecan and the proteasome inhibitor bortezomib in adult patients with solid malignancies. InProc Am Soc Clin Oncol. 2003; 22(1):136.

18. Schwartz R, Davidson T. Pharmacology, pharmacokinetics, and practical applications of bortezomib. Oncology (Williston Park). 2004; 18(14 Suppl 11):14-21.

19. Fairfield H, Falank C, Avery L, et al. Multiple myeloma in the marrow: pathogenesis and treatments. Ann N Y Acad Sci. 2016; 1364:32-51.

20. Woodruff RK, Ireton HJ. Multiple cranial nerve palsies as the presenting feature of meningeal myelomatosis. Cancer. 1982; 49(8):1710-2.

21. Leifer D, Grabowski T, Simonian N, et al. Leptomeningeal myelomatosis presenting with mental status changes and other neurologic findings. Cancer. 1992; 70(7):1899-904.

22. Pizzuti P, Pertuiset E, Chaumonnot F, et al. [Neuromeningeal sites of multiple myeloma: 3 cases and review of the literature]. Rev Med Interne. 1997; 18(8):646-51 23. Roddie P, Collie D, Johnson P. Myelomatous involvement of the dura mater: a rare complication of multiple myeloma. J Clin Pathol. 2000; 53(5):398-9.

24. Yeung SN, Paton KE, Dorovini-Zis K, et al. Histopathologic features of multiple myeloma involving the optic nerves. J Neuroophthalmol. 2008; 28(1):12-6.

25. Riley JM, Russo JK, Shipp A, et al. Central nervous system myelomatosis with optic neuropathy and intramedullary spinal cord compression responding to radiation therapy Jpn J Radiol. 2011; 29(7):513-6.

26. Grisold A, Weber C, Hainfellner J, et al. MRI negative meningeal myeloma with abducens nerve palsies responding to intrathecal chemotherapy. J Neurol Sci. 2014; 347(1-2):359-60.

27. Yilmaz SG, Ture G, Zengin MÖ, et al. Optic nerve and dura mater involvement as the first sign of multiple myeloma. Eur J Ophthalmol. 2015; 25(1):77-9.