International Journal of Hematology-Oncology and Stem Cell Research

Multiple Extramedullary Plasmacytoma in A Setting of Complete Bone Marrow Remission: Food for Thought

Negi Preety¹, Kingsley Pamela Alice¹, Jomi Chinnu¹, Mathew Amrith², George Sneha¹, Immanuel Vivek¹, Abraham Puliyelil Abraham¹

¹Department of Radiation Oncology, Christian Medical College & Hospital, Ludhiana, Punjab, India ²Department of Clinical Haematology and Haemato-Oncology and Bone Marrow Transplantation, Christian Medical College & Hospital, Ludhiana, Punjab, India

Corresponding Author: Preety Negi, Assistant Professor, Department of Radiation Oncology, Christian Medical College & Hospital, Ludhiana, Punjab, India. Tel: 09646881036. E-mail: drpreetinegi@gmail.com

> Received: 11, Feb, 2017 Accepted: 4, Apr, 2017

ABSTRACT

Extramedullary plasmacytoma as a mode of relapse in multiple myeloma (MM) is unusual. Current recommendations do not incorporate the routine use of 18-fluorodeoxyglucose positron emission tomographycomputed tomography (FDG PET/CT) imaging prior to haematopoietic stem cell transplant (HSCT) in MM. We report a case of relapsed MM with complete remission as per IMWG criteria. In the interim period, before the HSCT, the patient had localizing neurological signs and symptoms attributed to multiple extramedullary plasmacytomas. The uniqueness of this case is that this patient after complete marrow remission with no obvious external masses had unexpected, symptomatic multiple extramedullary plasmacytomas. This case illustrates the need for integration of FDG PET/CT imaging into routine pre-HSCT investigations in relapsed MM to prevent missing any asymptomatic extramedullary plasmacytomas.

Keywords: Haematopoietic stem cell transplantation, Multiple myeloma, Extramedullary plasmacytoma, Positron emission tomography

INTRODUCTION

Plasma cell dyscrasias are characterized by uncontrolled proliferation of plasma cells. Solitary plasmacytoma is the presence of neoplastic monoclonal plasma cells in either bone (solitary bone plasmacytomas) or soft tissue (extramedullary plasmacytomas) without evidence of systemic disease attributing to myeloma¹. The diagnosis of extramedullary plasmacytoma requires: Tissue biopsy showing monoclonal plasma cell histology; Bone marrow plasma cell infiltration < 5% of all nucleated cells; absence of osteolytic bone lesions

involvement; other tissue absence of or hypercalcemia or renal failure; low serum Mprotein concentration, if present^{2,3,4}. The incidence of extramedullary plasmacytoma is up to 18% in newly diagnosed MM patients and higher at relapse⁵. Extramedullary plasmacytomas can occur at any site. Approximately 80 - 90% patients involve the Mucosa-Associated Lymphoid Tissue of the upper airways. Case reports of involvement of the urinary bladder, central nervous system, orbit, gastrointestinal tract, liver, spleen, pancreas, lung, breast, skin, testis, parotid gland, mediastinum, and

thyroid gland exist^{2,6,7,8}. The mechanisms of extramedullary involvement in MM are poorly understood. Generally, extramedullary disease confers a poorer prognosis with high-risk molecular and histological features⁹. Here, we report a case of relapsed MM with extramedullary plasmacytomas involving multiple sites being diagnosed just before HSCT, thereby emphasizing on the utility of FDG PET/CT imaging in this setting.

Case report

We describe the case of a 56-year-old female who complained of swelling over the right side of forehead for 15 days. Magnetic resonance imaging (MRI) brain showed lytic lesion involving left frontal bone with erosion of inner and outer tables suggestive of plasmacytoma. Laboratory work-up revealed an elevated β2-microglobulin level of 3018 ng/ml, raised kappa-lambda ratio- 29.640 and presence of multiple myeloma band. Bone marrow examination confirmed the diagnosis of plasma cell neoplasm with 42% plasma cells. Under the suspicion of MM, the diagnosis was proved histopathologically by specimen from tumour attached to the dura that revealed hypercellular marrow with increased plasma cells. Diagnosis of MM, stage III (International Staging System) was made. Further work-up with FDG PET/CT imaging demonstrated multiple hypermetabolic lytic osseous lesions suggestive of mitotic osseous involvement.

Six cycles of Inj. Bortezomib 2 mg weekly along with Inj. Dexamethasone 40 mg weekly, and T. Thalidomide 100 mg (VTD regimen) were administered. She came to our hospital 1 year after the first treatment with relapse of MM. At this time, she was treated with 4 cycles of VTD regimen and achieved complete marrow remission. Further plan was to proceed with the HSCT.

However, just before her planned transplant date, she developed weakness of both lower limbs, low backache which progressed to difficulty in walking over a couple of days. MRI Brain showed two lobulated extra-axial dural based soft tissue lesions in left frontal and parietal regions measuring 47 x 15 mm and 10 x 8 mm, respectively with perilesional edema. Whole spine screening showed

diffuse altered signal intensity of all visualized vertebrae with ill-defined focal lesions and a softtissue component at the S3 - S5 level in the presacral region, extending into the left S3 and S4 neural foramina. There was similar soft tissue component in the left paraspinal region on left side at S1 level and in right paravertebral region at D7 vertebral level, measuring about 25 x 14 mm. There was thin enhancing epidural soft-tissue mass (approx. 5.7 mm) at the L5 - S1 level causing mild spinal canal compression with possible minimal extension along the neural foramina (Figures 1 & 2). In addition, her physical examination revealed a 2 x 2 cm deposit in the left hypochondrium. This was histologically confirmed plasmacytoma as (extramedullary relapse of MM). There was no evidence of clonal plasma cells in the marrow or monoclonal (M) serum protein. Palliative radiation therapy was applied to dural-based lesions in the left fronto-parietal region, presacral lesion and left pelvis by 3-dimensional conformal radiation therapy (3DCRT) to a dose level of 4500 cGy in 25 fractions.

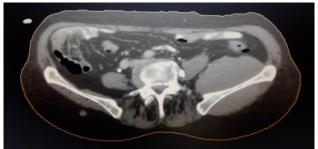

Figure 1: CT scan showing huge left paraspinal mass on the left side

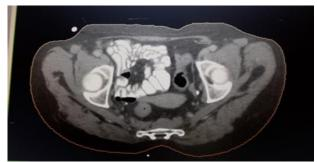

Figure 2: CT scan showing presacral mass

DISCUSSION

Extramedullary plasmacytoma is involvement of any tissue outside the skeleton, with no clinical

evidence of MM¹⁰. The diagnostic criteria for extramedullary plasmacytoma include plasma cell infiltration, normal skeletal survey, normal bone marrow (plasma cell infiltration < 5% of all nucleated cells), no related organ or tissue impairment and no M-protein in serum and / or urine¹. Extramedullary relapse of MM is quite uncommon, comprising only 3% of all patients with plasma cell myeloma¹¹.

In our case, the patient was a 56-year- old MM woman with extramedullary plasmacytomas, involving the abdominal wall and pelvic region. This malignancy has been reported to be more common in male patients (75%) with a median age of 55 years. Of all extramedullary plasmacytomas, up to 80% have been recorded as arising in the head and neck region (nose, sinuses, and nasopharynx). Other sites reported are gastrointestinal tract, lungs, breasts, testes, and skin^{2,12}.

She received six cycles of VTD chemotherapy and achieved complete remission, which lasted approximately 12 months when she relapsed. Relapse is still a frequent problem for patients with MM, and whenever it occurs, there is almost nil chance for a cure with available current treatment options. However, remissions can be achieved in relapsed patients, but these tend to be shorter than first treatment responses^{13,14}. Similar to this, we found a case of pulmonary plasmacytoma in a 66year old man, who had been treated with VAD (vincristine, adriamycin, dexamethasone) chemotherapy for MM. This patient was declared free of disease after 4 cycles of chemotherapy. Three months later, the patient had multiple masses in the lungs visible on imaging¹⁵.

Extramedullary plasmacytoma during relapse of MM versus primary extramedullary plasmacytoma are considered two entirely different clinical entities due to relatively benign nature of primary extramedullary plasmacytoma as compared to extramedullary plasmacytoma as part of relapse of MM¹⁶. Even different types of extramedullary relapse of MM have significant differences in prognosis of these patients. Pour L et al. reported that patients with soft tissue-related extramedullary relapse had significantly poorer overall survival as compared to bone-related extramedullary relapse

patients (30 vs. 45 months; p = 0.022)¹⁷. In addition, overall survival from diagnosis was 5 months for soft tissue-related extramedullary relapse when compared to 12-month overall survival for bonerelated extramedullary relapse. We can assume that early detection with accurate diagnosis of extramedullary plasmacytoma in a diagnosed patient of MM is of paramount importance since this finding usually carries a worse prognosis¹⁸.

Nuclear imaging enables the identification of active disease by directly targeting the specific cellular properties of malignant plasma cells. FDG PET/CT imaging offers superior detection of myeloma bone disease and extramedullary manifestations¹⁸. Extramedullary plasmacytomas being diagnosed with FDG PET/CT imaging have been reported at sites such as gall bladder¹⁹. Detection of new disease activity in relapsed MM with the help of whole body skeletal survey, MRI or bone marrow biopsy is quite difficult. De Waal et al. reported that FDG PET-CT imaging might be helpful in such situation²⁰.

Currently, there is sufficient convincing data that FDG PET/CT imaging is emerging as an additional tool for detecting bone, bone marrow and extramedullary involvement in relapsed MM patients. There is ongoing research concerning the recommendations for the FDG PET/CT imaging prior to HSCT since a high incidence of extramedullary relapses have been reported following autologous and allogeneic stem cell transplant ^{21,22}.

Search of literature revealed a case report of a 43year-old MM patient who had early relapse after autologous stem cell transplantation. At the time of relapse, he was planned for allogeneic stem cell transplantation. The patient was asymptomatic with negative examination findings. FDG PET/CT imaging was performed as a part of standard work-up prior to allogeneic stem cell transplantation which detected symmetrical FDG uptake in the testes²³. As in our case report, these authors reported the value of FDG PET/CT in face of pre-allogenic stem cell transplantation thereby allowing the treating clinicians to detect an early and asymptomatic extramedullary relapse.

Our case illustrates two main learning points: Firstly, the incidence of extramedullary plasmacytoma in a setting of relapsed MM is rare and is even more so in a relapsed and treated MM with complete marrow remission. Secondly, before embarking on an expensive treatment modality with the aim of cure such as HSCT implementation of comprehensive imaging like FDG PET/CT can serve as a one-stop shopping imaging technique to rule out any extramedullary plasmacytoma.

Based on the findings of complete bone marrow remission, if our patient had proceeded to undergo HSCT it would have resulted in failure with extramedullary disease clinically manifesting after the expensive marrow directed treatment. This case shows that FDG PET/CT imaging is an appropriate tool for detecting asymptomatic extramedullary plasmacytoma in a known patient of MM following complete remission in bone marrow before embarking on HSCT.

CONCLUSION

Experience regarding the role of FDG PET/CT imaging in patients with extramedullary plasmacytoma at relapse of MM is scanty. This case report highlights the importance of FDG PET/CT imaging prior to embarking on bone marrow haematopoietic stem cell transplantation in patients with relapsed multiple myeloma and complete remission in bone marrow to rule out any asymptomatic extramedullary disease.

REFERENCES

1. Kilciksiz S, Karakoyun-Celik O, Agaoglu FY, et al. A review for solitary plasmacytoma of bone and extramedullary plasmacytoma. ScientificWorldJournal. 2012; 2012: 895765

2. Galieni P, Cavo M, Pulsoni A, et al. Clinical outcome of extramedullary plasmacytoma. Haematologica. 2000; 85(1):47-51.

3. Sabir H, Kumnhare S, Parate A, et al. A 65-year old female with synchronous HIV and Extramedullary Plasmacytoma of Maxillary Sinus. Gulf J Oncolog. 2015; 1(19):18-23.

4. Zhang I, Zhang X, Zhang R, et al. 18F-FDG PET/CT Metabolic activity in a patient with solitary extramedullary plasmacytoma of the lung. Clin Nucl Med. 2016; 41(3):232-4.

5. Blade J, Fernandez de Larrea C, Rosinol L, et al. Softtissue plasmacytomas in multiple myeloma: incidence, mechanisms of extramedullary spread and treatment approach. J Clin Oncol. 2011; 29(28):3805-12.

6. Güler N. Extramedullary plasmacytoma: tumour occurrence and therapeutic concepts. Cancer. 2000; 88(1):240-2.

7. Liebross RH, Ha CS, Cox JD, et al. Clinical course of solitary extramedullary plasmacytoma. Radiother Oncol. 1999; 52(3):245-9.

8. Puliga G, Olla L, Bellisano G, et al. Solitary extramedullary plasmacytoma of the thyroid gland associated with multinodular goiter: case report and review of literature. Pathologica. 2011; 103(3):61-3.

9. Aguado B, Iñigo B, Sastre JL, et al. Extramedullary plasmacytomas in the context of multiple myeloma. Adv Ther. 28 Suppl 7:7-13

10. Lu YY, Chen JH, Lin WY, et al. FDG PET or PET/CT for detecting intramedullary and extramedullary lesions in multiple myeloma: a systematic review and meta-analysis. Clin Nucl Med. 2012; 37(9):833-7.

11. Caldarella C, Annunziata S, Pagano L, et al. Improved detection of minimal residual disease by 11C-methionine PET/CT in a young patient with unusual extramedullary presentation of recurrent multiple myeloma. Clin Nucl Med. 2017; 42(2): e130-e134.

12. Knowling MA, Harwood AR, Bergsagel DE. Comparison of extramedullary plasmacytomas with solitary and multiple plasma cell tumours of bone. J Clin Oncol. 1983; 1(4):255-62.

13. Krivanova A, Hájek R, Krejcí M, et al. Second autologous transplantation for multiple myeloma patients relapsing after the first autograft- a pilot study for the evaluation of experimental maintenance therapies. Report of the prospective non-randomized pilot study of the Czech Myeloma Group. Onkologie. 2004; 27(3):275-9.

14. Barlogie B, Anaissie E, van Rhee F, et al. Reiterative survival analyses of total therapy 2 for multiple myeloma elucidate follow-up time dependency of prognostic variables and treatment arms. J Clin Oncol. 2010; 28(18):3023-7.

15. Sung PS, Song JH, Park CW. A case of multiple pulmonary plasmacytomas after complete remission of multiple myeloma. Tuberc Respir Dis. 2010; 69(2):129-133.

16. Rau T, Kamaya A. Relapsed extramedullary multiple myeloma presenting as bilateral solid perirenal masses. Radiol Case Rep. 2015; 2(4):93.

17. Pour L, Sevcikova S, Greslikova H, et al. Soft-tissue extramedullary multiple myeloma prognosis is significantly worse in comparison to bone-related extramedullary relapse. Haematologica. 2014; 99(2):360-4.

 Bredella MA, Steinbach L, Caputo G, et al. Value of FDG PET in the assessment of patients with multiple myeloma. AJR Am J Roentgenol. 2005; 184(4):1199-204.
Fakhri AA, Rodrigue PD, Fakhri AF. Extramedullary plasmacytoma of the gallbladder detected on fluorine 18-fluorodeoxyglucose positron emission tomography / computed tomography. J Clin Imaging Sci. 2016; 6: 40.

20. de Waal EG, Glaudemans AW, Schröder CP, et al. Nuclear medicine imaging of multiple myeloma, particularly in the relapsed setting. Eur J Nucl Med Mol Imaging. 2017; 44 (2):332-341.

21. Yang G, Geng C, Li Y, et al. Multiple myeloma with extramedullary plasmacytoma invading the skin and eyeballs following autologous stem cell transplantation: A case report. Exp Ther Med. 2013; 6(4):883-886.

22. Fernándezde Larrea C, Jiménez R, Rosiñol L, et al. Pattern of relapse and progression after autologous SCT as upfront treatment for multiple myeloma. Bone Marrow Transplant. 2014; 49(2):223-7.

23. Gonzalez de la Calle V, Alonso S, Del Carmen S, et al. Bilateral synchronous testicular plasmacytoma as extramedullary relapse in high-risk multiple myeloma patient. Ann Hematol Oncol.2015; 2(4):1032.